

**(1)**



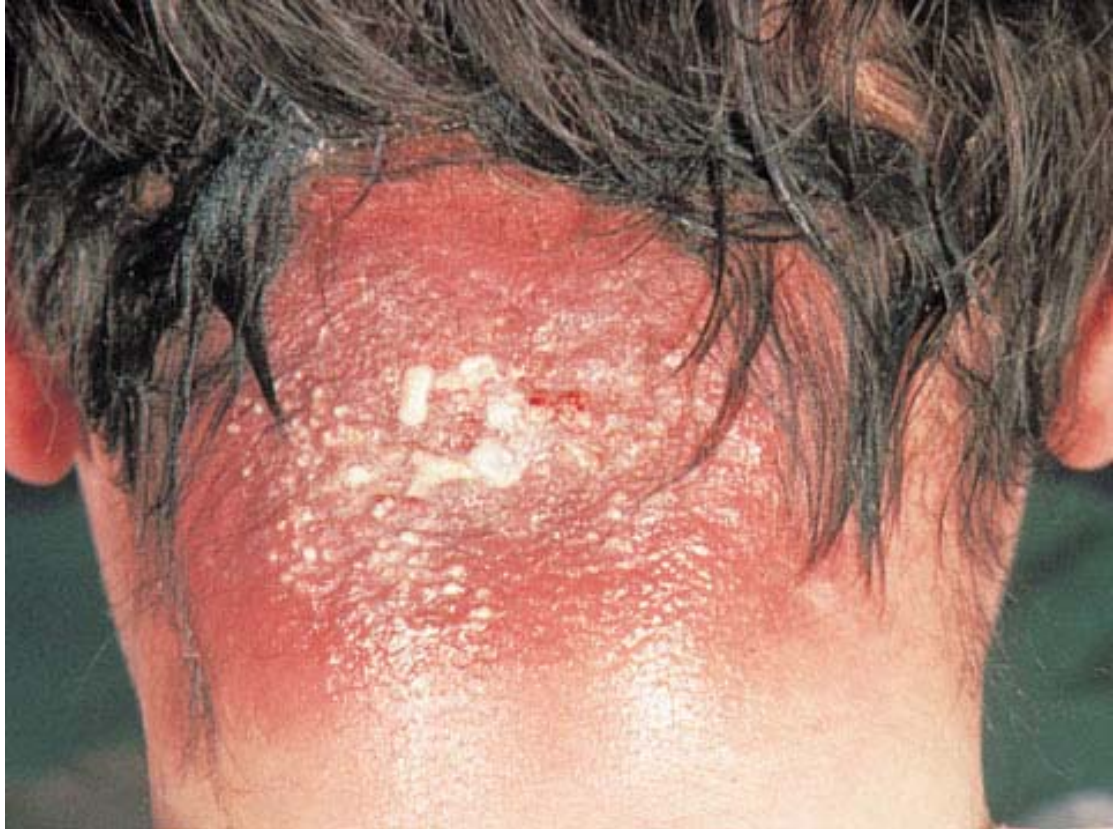

**Carbuncle in the neck of a 52-year-old patient with D M 2**

(2)



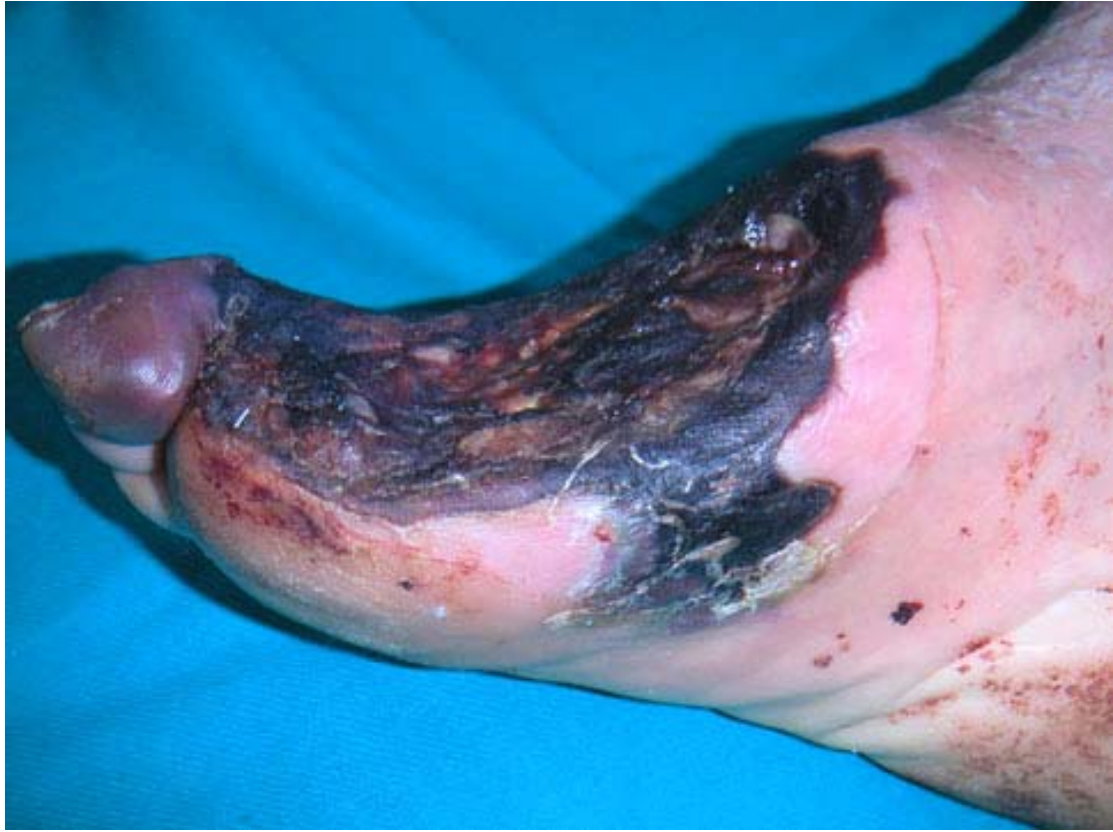

**Diabetic foot with acute ischemia after 10 days of negligent infection**

(3)



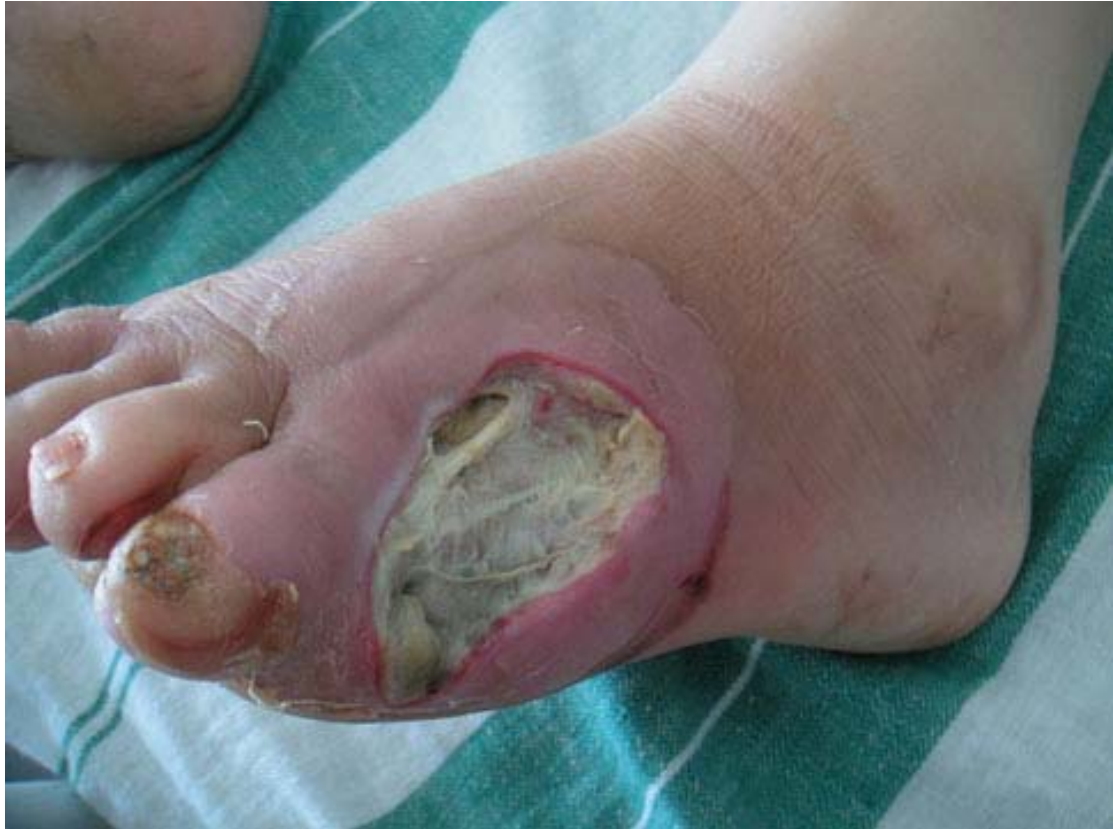

**Deep infection in the anterior face of left foot reached the muscular tendons**

(5)



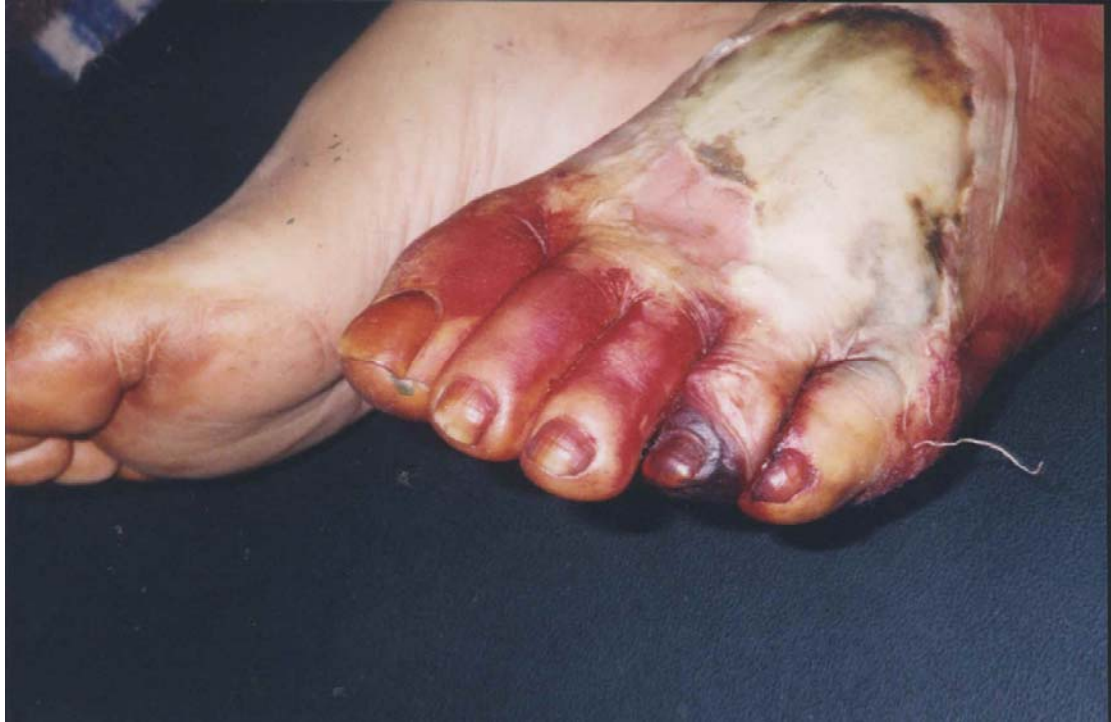

**Infection & necrosis with edema on anterior face of left foot of a patient with DM2**

(6)



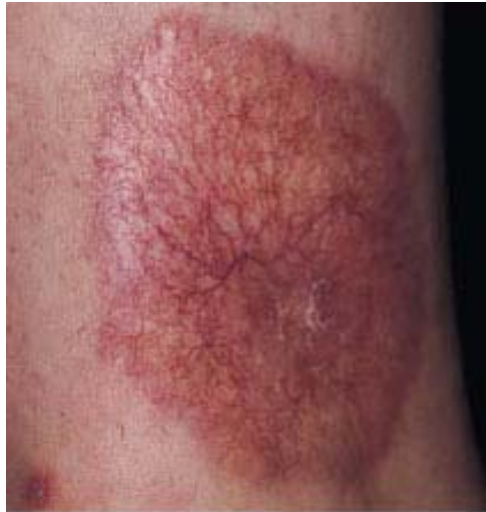

A.



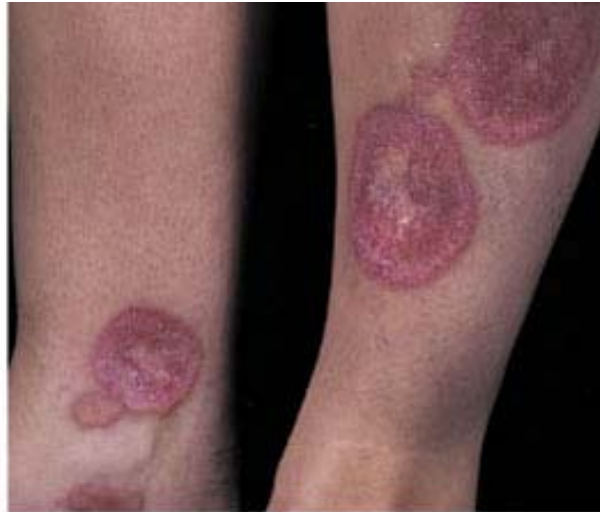

B.



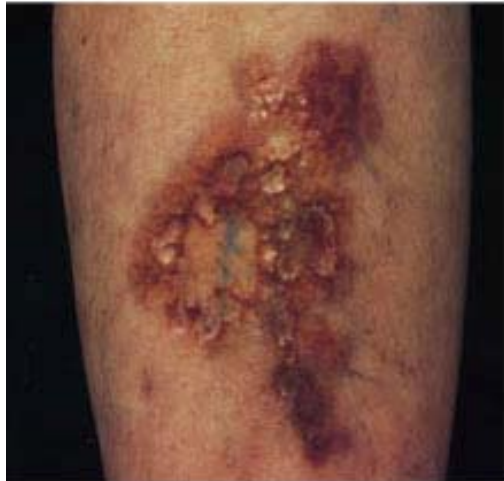

C.

**Necrobiosis lipoidica on the legs of a diabetic patient**

(7)



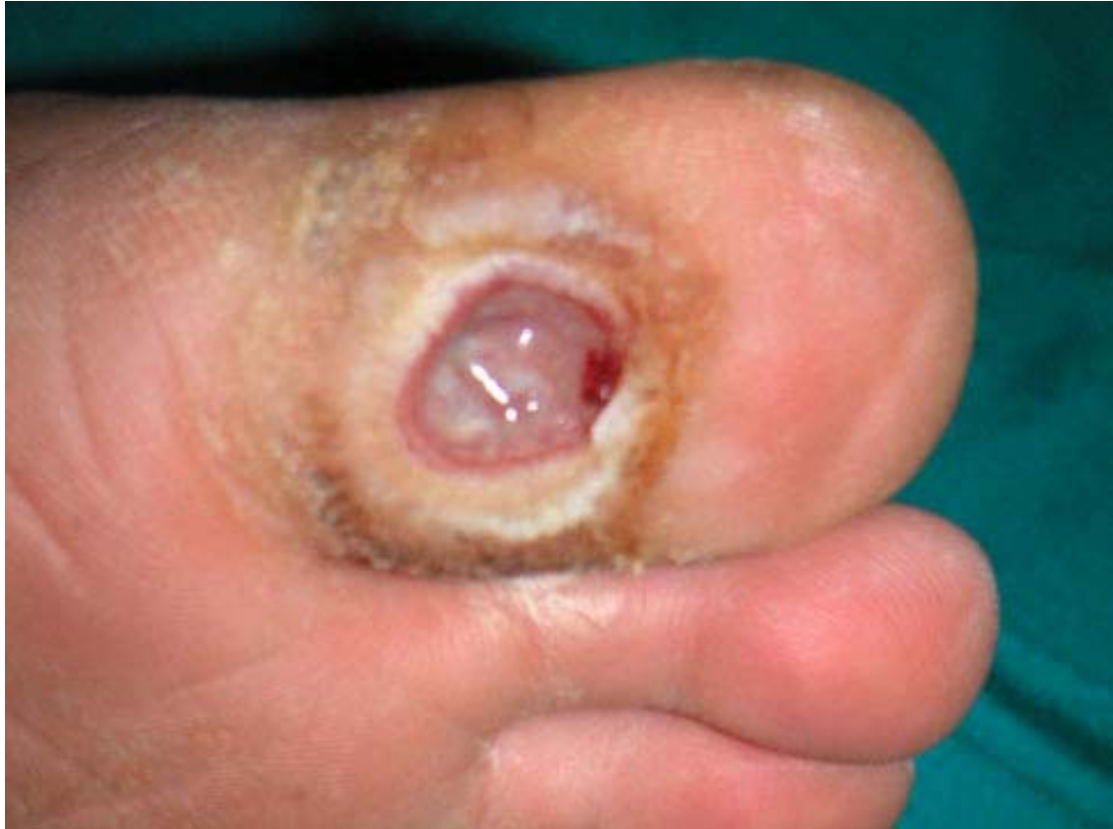

**Perforating ulcer on a diabetic patient's toe, with hyperkeratosis border due to mechanic pressure.  
(The patient still walking)**

(8)



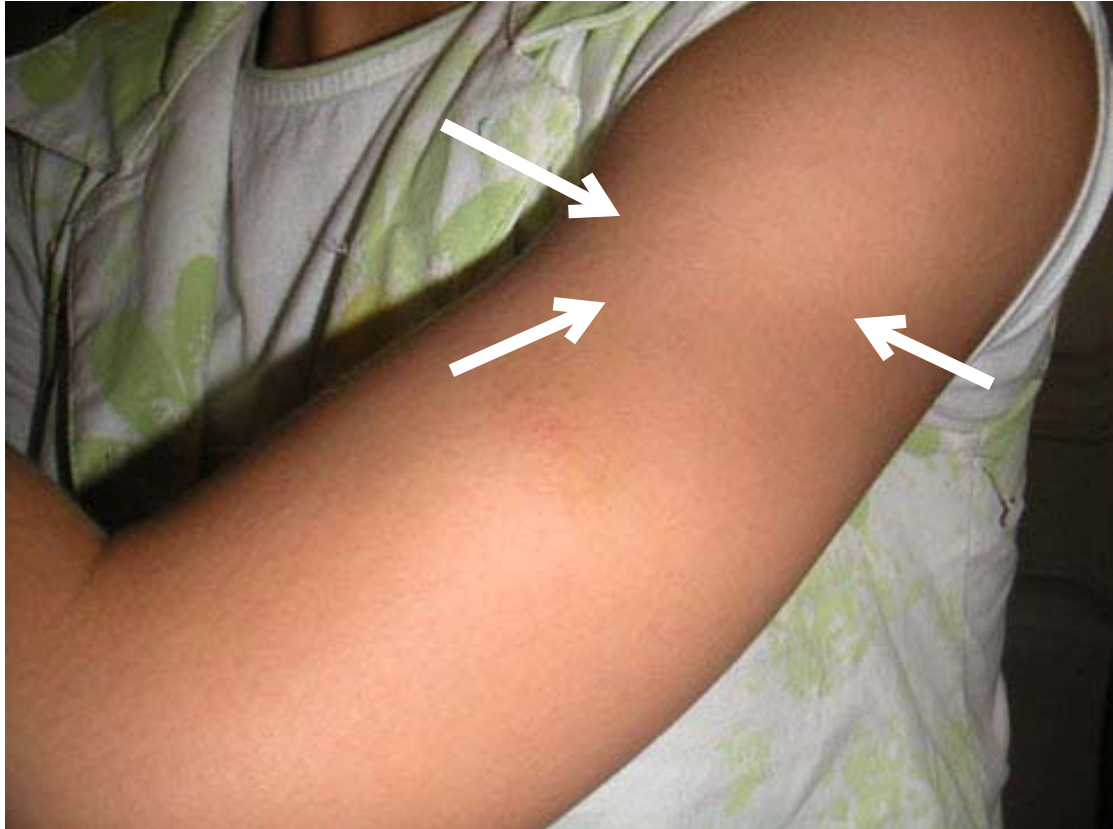

**Rare case of lipodystrophia with Human insulin in a  
13-year-old girl with DM1**

**(10)**



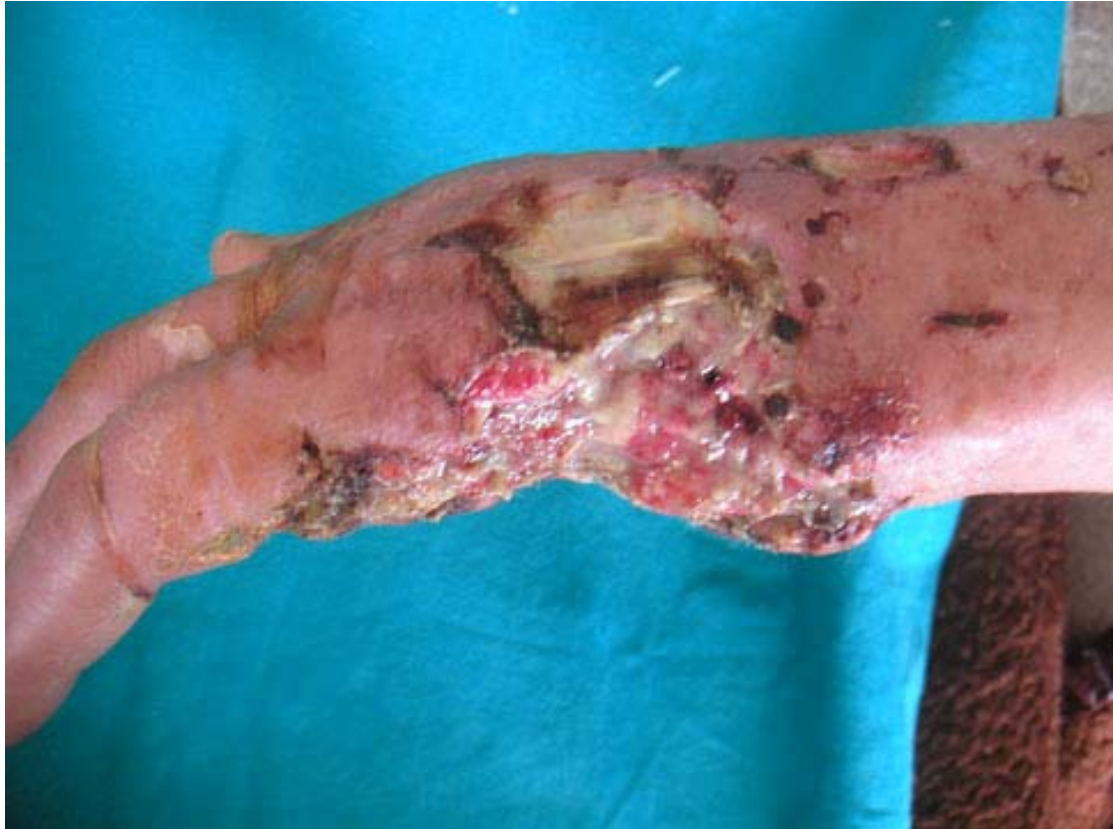

**Residual infection on hand after amputation of two fingers  
of a 46-year-old lady with DM2**